DR JOSHI

30/01/2021 19:18:09

82 Years

Male

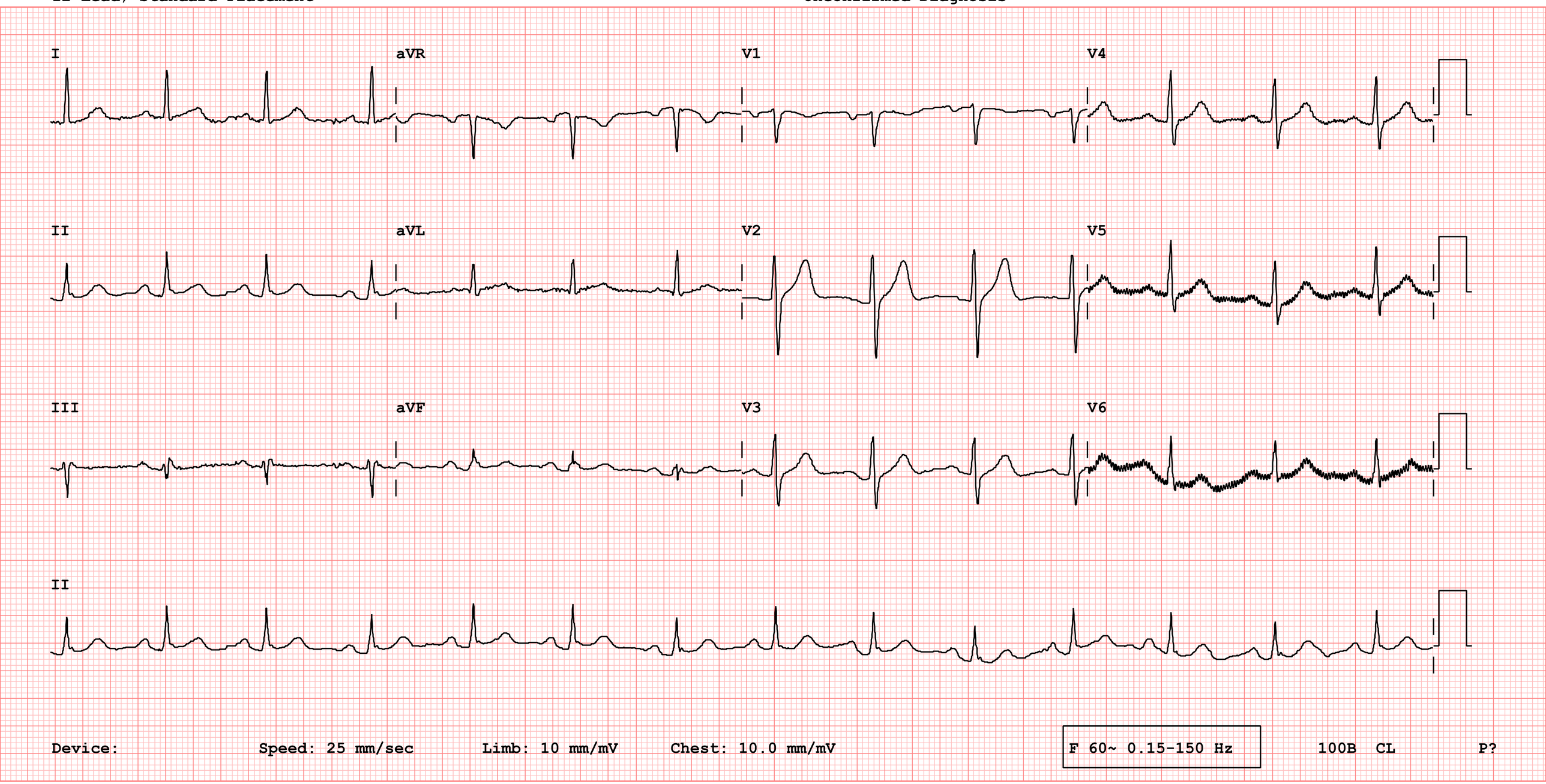
SRINIVASA HEART CENTRE,HNK,WGL.

Rate	82	. SINUS RHYTHM	normal P axis, V-rate 50- 99
RR	732	. PROBABLE LEFT ATRIAL ENLARGEMENT	P >50mS, <-0.10mV V1
PR	193		
QRSD	90		
QT	359		
QTcB	420		
QTcF	398		
--AXIS--			
P	50		
QRS	35		
T	29		

- BORDERLINE ECG -

12 Lead; Standard Placement

Unconfirmed Diagnosis



Device:

Speed: 25 mm/sec

Limb: 10 mm/mV

Chest: 10.0 mm/mV

F 60~ 0.15-150 Hz

100B CL

P?